VETCT

Teleradiology | Teleconsulting | Education



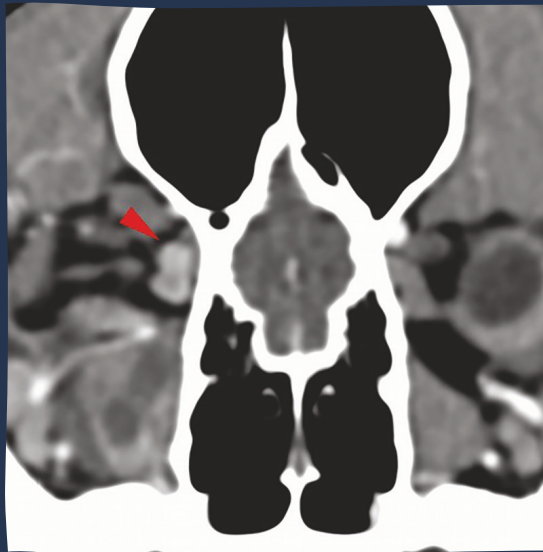

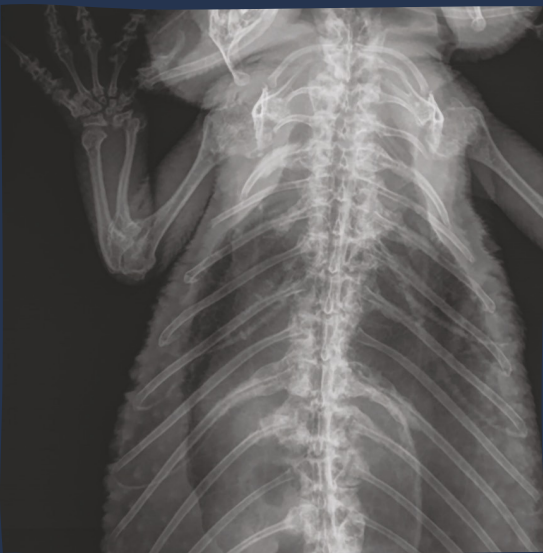

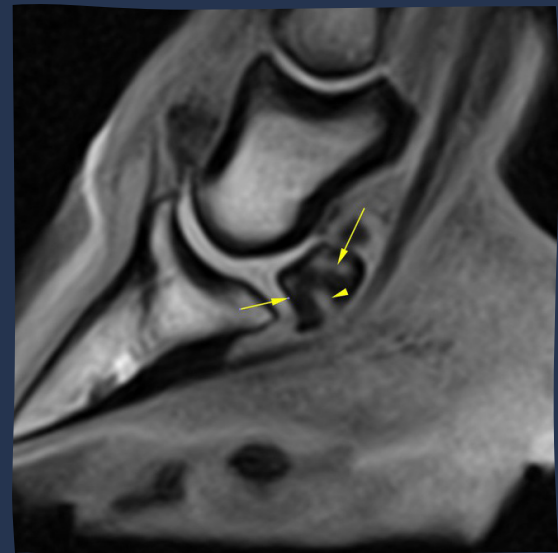

TELERADIOLOGY

Expert interpretation of radiographs, MRI and CT with annotated images





VETCT

Teleradiology | Teleconsulting | Education

Reporting Service: CT

Species: Canine

Breed: Border Collie

Sex: Male Entire

Age: 4 months

Clinical History:

4 month old BC puppy that probably had some kind of traumatic incident yesterday evening, very painful and stiff neck, epistaxis upon arrival, a bit ataxic movement. Cranial nerves ok, proprioception ok. Questions to be answered:

X-rays suspicious of trauma/luxation in the atlanto-axial joint, but very hard to position the puppy good enough for x-rays. Other findings?

Number of series / images: 3 / 1221

Series: TUNNA BONE , IDOSE (3), TUNNA SOFT, IDOSE (3), TUNNA SOFT, IDOSE (4)

Study dated: 01/Oct/2021

Study received: 01/Oct/2021

Anatomic regions: Spine C1 - T2/Neck

Details of study and technical comments: CT study of the cervical vertebral column in one and soft tissue algorithms pre and post-contrast dated 1st October 2021. Patient in sternal decubitus. The image quality is good.

Diagnostic interpretation:



Reported by VetCT

t. +44 (0) 1223 790439 www.vet-ct.com e. info@vet-ct.com

Co Number 6955449 Registered Office in UK VetCT, Broers Building, 21 JJ Thomson Avenue, Cambridge, CB3 0FA, United Kingdom
ABN 24601862220 Registered Office in Australia VetCT, Unit 3, 6 Riseley Street, Applecross, WA 6153, Australia

This report is based on the available history and radiographic interpretation only and not on a physical examination of the patient. It has been prepared specifically for interpretation by the currently licensed and registered veterinary surgeon responsible for the care of this patient.

There is a complete, displaced, transverse fracture in the mid portion of the body of C2, between the intercentrum 2 and the centrum 2 (green arrowhead). The margins of the fracture are sharp/pointed. The caudal part of the fractured C2 vertebral body is displaced in cranial and dorsal direction inside the vertebral canal, overriding the cranial fragment. Cranially, the fracture involves the ventral surface of the floor of the vertebral canal. Bilaterally, the fracture involves the ventrolateral aspect of the cranial articular surface of C2. The caudal fragment of C2-which contains the neural arch- is luxated in cranial and dorsal direction and overlaps the caudodorsal surface of the arch of C1 (pictures below). There is marked misalignment between the dorsal lamina of C1 and the dorsal lamina of C2. The dens of the axis has normal size, shape, contour, and attenuation. The alignment of the dens related to C1 vertebral foramen is normal with the dog in this position, but there is mild widening of the ventral articular joint space C1-C2. The transverse atlantal ligament looks intact. There is a small focus of mineral attenuation in the ventral atlantooccipital membrane with no additional abnormalities.



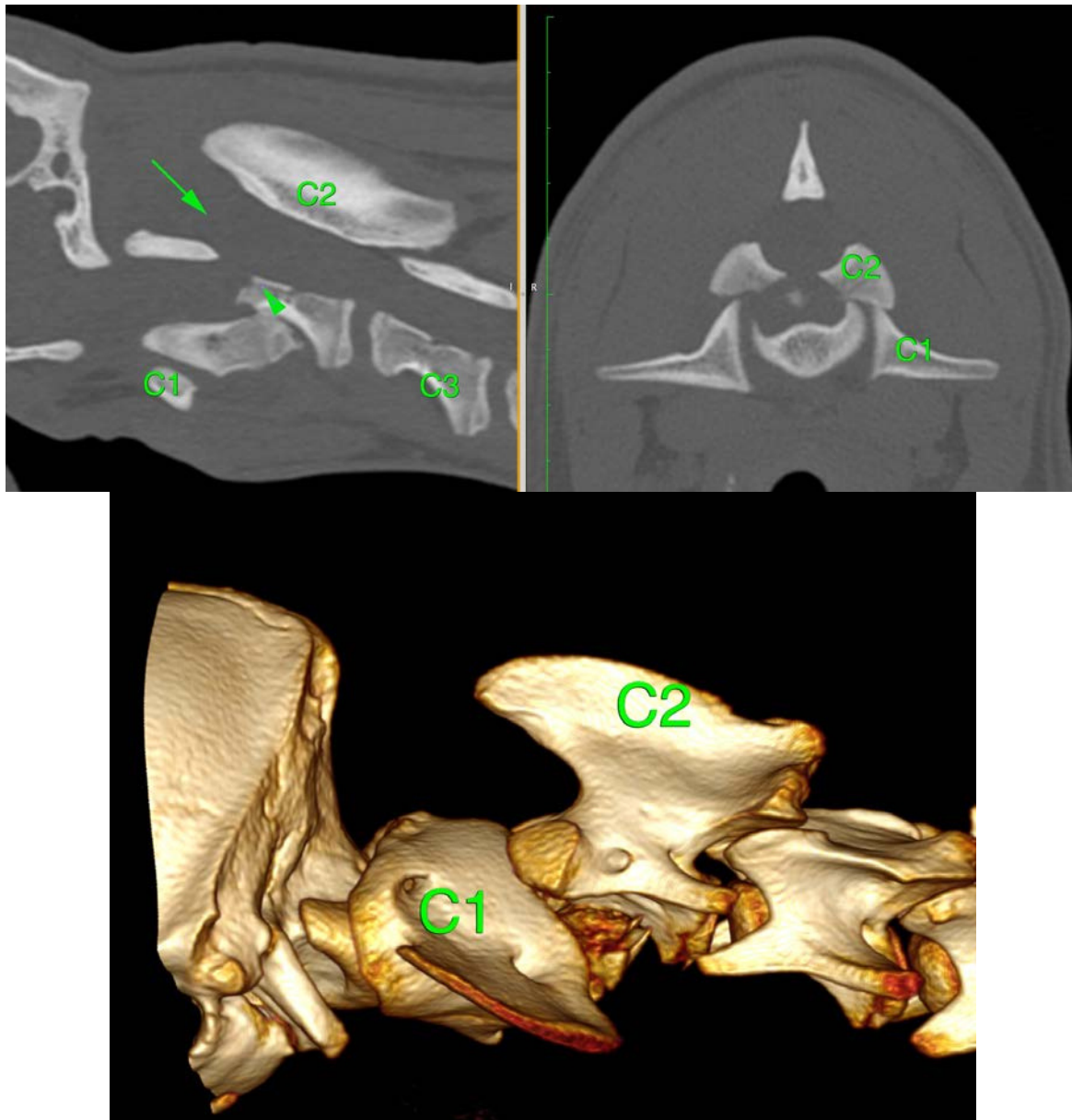

Reported by VetCT

t. +44 (0) 1223 790439 **www.vet-ct.com** **e.** info@vet-ct.com

Co Number 6955449 Registered Office in UK VetCT, Broers Building, 21 JJ Thomson Avenue, Cambridge, CB3 0FA, United Kingdom

ABN 24601862220 Registered Office in Australia VetCT, Unit 3, 6 Riseley Street, Applecross, WA 6153, Australia

This report is based on the available history and radiographic interpretation only and not on a physical examination of the patient. It has been prepared specifically for interpretation by the currently licensed and registered veterinary surgeon responsible for the care of this patient.



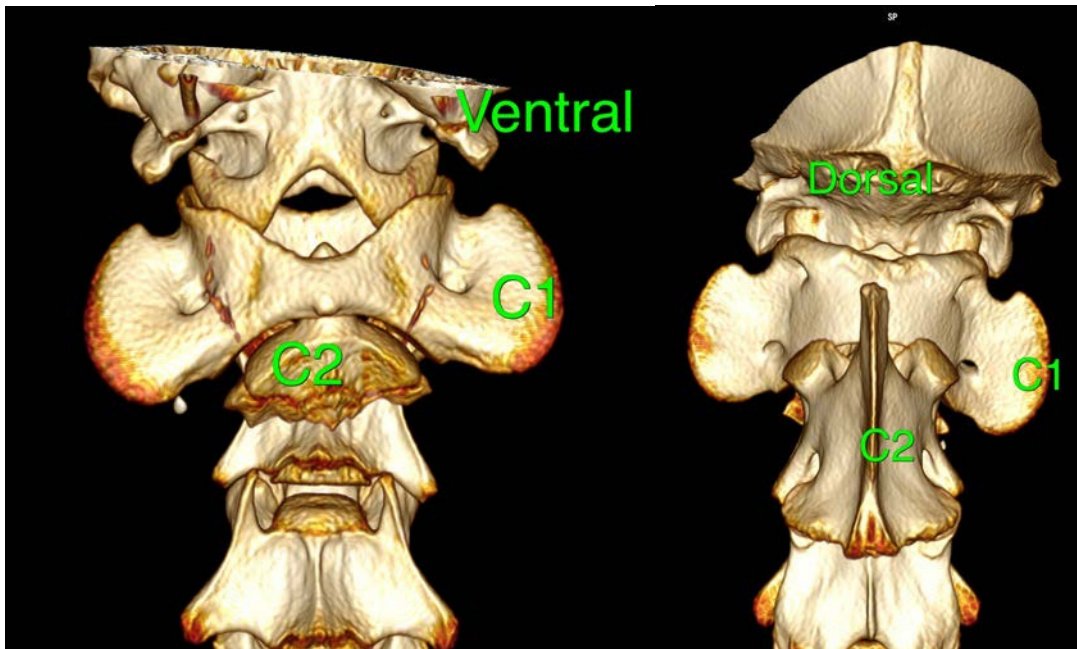

As a result of the vertebral fracture and dorsal luxation of C2, there is marked stenosis of the vertebral canal between C1 and C2, with dorsal displacement and compression of the spinal cord (magenta arrowheads). There is widening of the subarachnoid space cranial to the fracture, and the attenuation of the spinal cord is heterogeneous. Caudal to the fracture, the spinal cord looks swollen. There is distension of the C1-C2 joint space with presence of effusion (long magenta arrow).

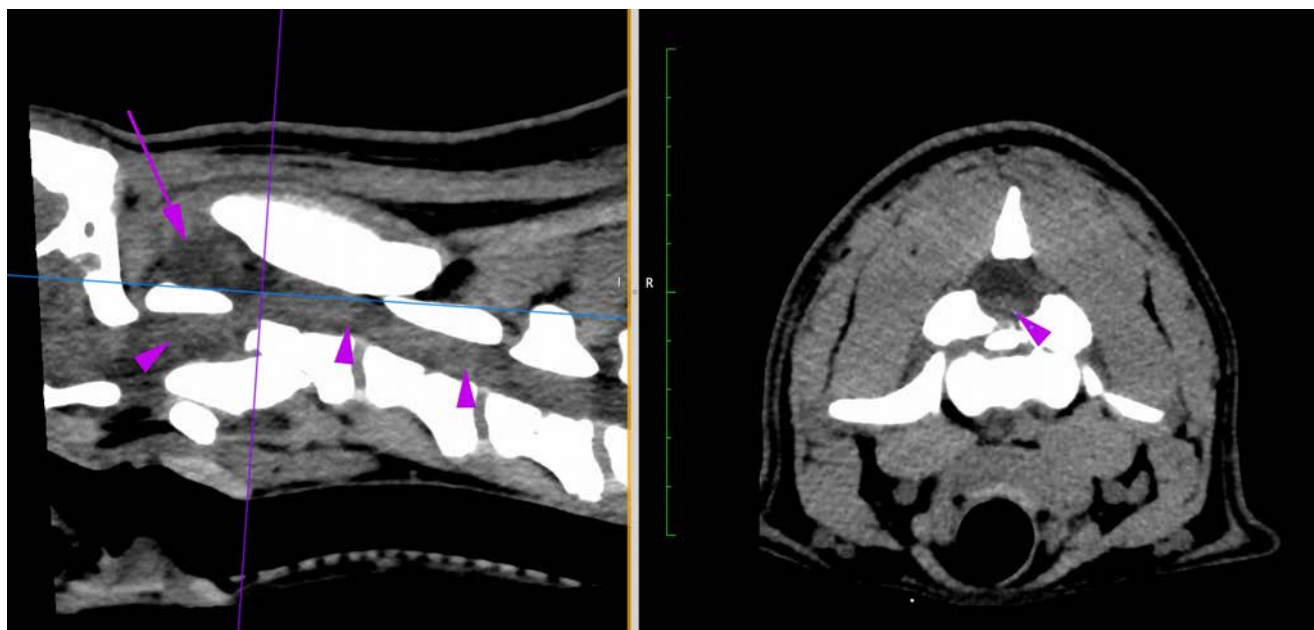

Reported by VetCT

t. +44 (0) 1223 790439 www.vet-ct.com e. info@vet-ct.com

Co Number 6955449 Registered Office in UK VetCT, Broers Building, 21 JJ Thomson Avenue, Cambridge, CB3 0FA, United Kingdom
ABN 24601862220 Registered Office in Australia VetCT, Unit 3, 6 Riseley Street, Applecross, WA 6153, Australia

This report is based on the available history and radiographic interpretation only and not on a physical examination of the patient. It has been prepared specifically for interpretation by the currently licensed and registered veterinary surgeon responsible for the care of this patient.



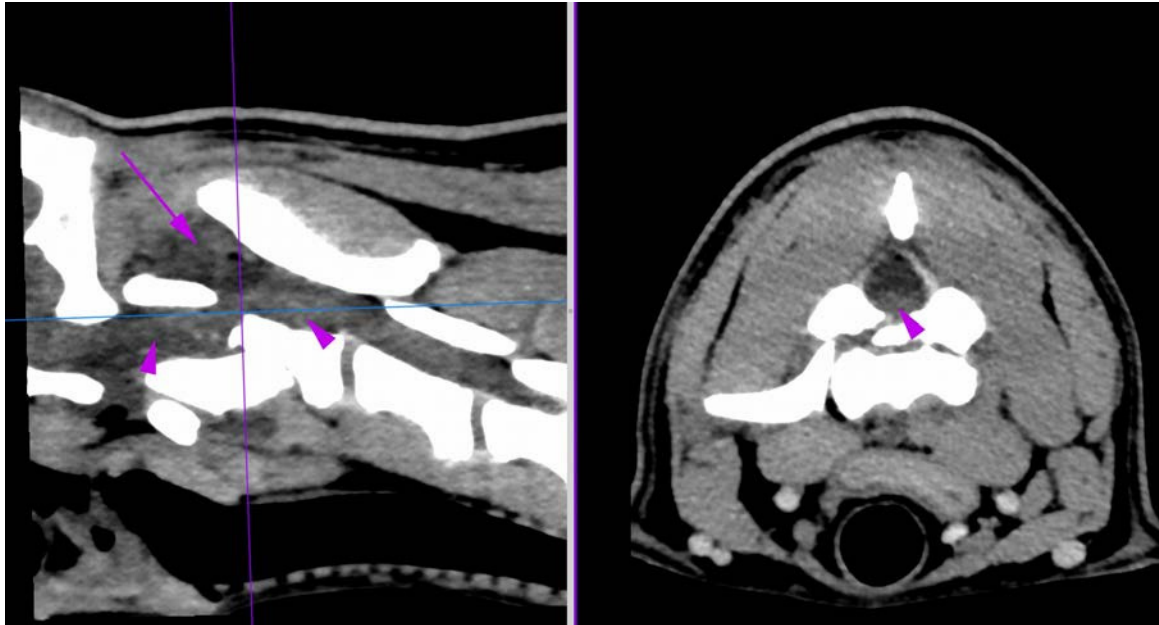

There is increased mineral attenuation in the longus capitis muscles ventral to C2 at the fracture site, and presence of fluid attenuation in the facial planes and subcutis. The atlantooccipital joint is normal. No other fractures/fissures are detected in the vertebral column.

There are subtle irregularities in the subchondral bone of the humeral heads bilaterally (arrowheads below) with no additional abnormalities.



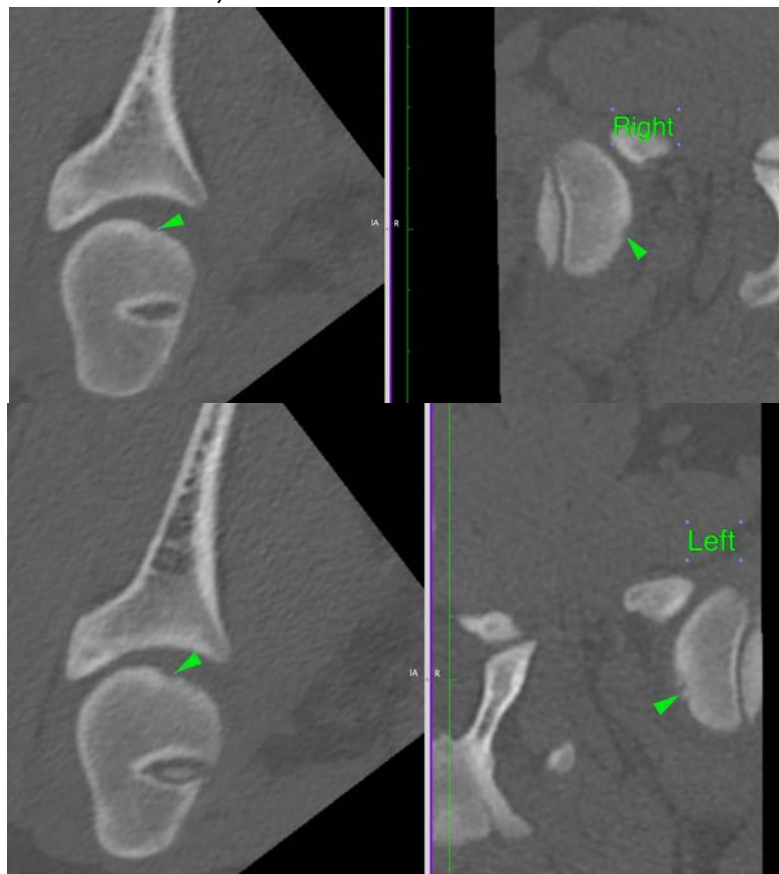

Reported by VetCT

t. +44 (0) 1223 790439 www.vet-ct.com e. info@vet-ct.com

Co Number 6955449 Registered Office in UK VetCT, Broers Building, 21 JJ Thomson Avenue, Cambridge, CB3 0FA, United Kingdom

ABN 24601862220 Registered Office in Australia VetCT, Unit 3, 6 Riseley Street, Applecross, WA 6153, Australia

This report is based on the available history and radiographic interpretation only and not on a physical examination of the patient. It has been prepared specifically for interpretation by the currently licensed and registered veterinary surgeon responsible for the care of this patient.

There are small gas inclusions in the subcutaneous fat of the right dorsolateral cervical region.

Conclusions:

1. Acute, complete, displaced fracture of the mid portion of the vertebral body of C2 with cranial and dorsal luxation of the caudal fragment. Traumatic origin. Non-stable.

a. The fracture involves the ventral surface of the floor of the vertebral canal and the ventral aspect of the cranial articular surface bilaterally.

b. C1-C2 vertebral luxation.

c. Severe stenosis of the vertebral canal at the fracture site with severe spinal cord compression. Spinal cord oedema/contusion is expected. See comments.

d. C1-C2 joint distension/effusion.

e. Changes in the soft tissues of the neck compatible with oedema, inflammation, haematoma.

2. Small irregularities in the surface of the humeral heads: normal (young patient) vs. osteochondrosis.

3. Gas inclusions on the right lateral aspect of the neck: most likely iatrogenic. Open wounds are considered less likely.

Additional comments:

The lesion observed at C2 can explain part of the clinical signs. CT of the head can be considered to exclude additional fractures /trauma that could explain epistaxis or reveal additional lesions in the skull/brain. The status of the spinal cord cannot be completely assessed on CT. MRI would be helpful, if clinically indicated.

If you have any queries regarding this report then please "Add a comment" on the VetCT platform or contact info@vet-ct.com



Reported by VetCT

t. +44 (0) 1223 790439 www.vet-ct.com e. info@vet-ct.com

Co Number 6955449 Registered Office in UK VetCT, Broers Building, 21 JJ Thomson Avenue, Cambridge, CB3 0FA, United Kingdom

ABN 24601862220 Registered Office in Australia VetCT, Unit 3, 6 Riseley Street, Applecross, WA 6153, Australia

This report is based on the available history and radiographic interpretation only and not on a physical examination of the patient. It has been prepared specifically for interpretation by the currently licensed and registered veterinary surgeon responsible for the care of this patient.



VETCT

Teleradiology | Teleconsulting | Education

Reporting Service: MRI

Species: Canine Breed: Crossbreed, large Sex: Male Neutered Age: 12 years, 8 months

Clinical History:

-3 episodes of acute onset seizures that started 11/7/21. Diarrhoea in the past 2 days with several bilious vomits and showed HL weakness.

-No known access to toxins.

-Unilateral tieback L arytenoid 04/21.

-PE: Obtunded. Head tilt to L

The drugs that patient had been on prior to the MRI:

1) Mannitol 20% 0.8g/kg IV

2) Dexamethasone 0.2mg/kg IV

3) Levetiracetam 60mg/kg IV

4) Phenobarbitone 6mg/kg IV

5) Maropitant 1mg/kg IV



Reported by VetCT

t. +44 (0) 1223 790439 www.vet-ct.com e. info@vet-ct.com

Co Number 6955449 Registered Office in UK VetCT, Broers Building, 21 JJ Thomson Avenue, Cambridge, CB3 0FA, United Kingdom

ABN 24601862220 Registered Office in Australia VetCT, Unit 3, 6 Riseley Street, Applecross, WA 6153, Australia

This report is based on the available history and radiographic interpretation only and not on a physical examination of the patient. It has been prepared specifically for interpretation by the currently licensed and registered veterinary surgeon responsible for the care of this patient.

6) Ondansetron 0.3mg/kg IV

7) Paracetamol 10mg/kg IV

Number of series / images: 11 / 497

Series: APPARENT DIFFUSION COEFFICIENT (MM²/S), DOR T2, LOCALIZER, SAG T2, TRANS DWI, TRANS T1 FS 3D+C, TRANS T1 SE, TRANS T1 SE C+, TRANS T2, TRANS T2 FLAIR, TRANS T2* GRE SHIM

Study dated: 13/07/2021

Study received: 13/07/2021

Anatomic regions: Head

Details of study and technical comments: MRI of the brain with T2w, FLAIR, T1w (pre and post-contrast images), T2* GRE and DWI sequences. Images are acquired in 3 planes. The images are of excellent quality.

Diagnostic interpretation:

BRAIN: The brain is abnormal in appearance with bilaterally symmetrical focal areas of homogenous T2 hyper-intensity within grey matter involving the caudal colliculi, vestibular nuclei, red nuclei and ventromedially in the thalamus. There are similar lesions in the midline of the ventral para-aqueductal grey matter and the cerebellar nodulus. There is no mass effect or atrophy associated with the lesions. No diffusion abnormalities are visible and there are no hemorrhages on the T2* GRE images. On the T1w images the lesions are iso-mildly hypointense. The post-contrast images show dense, moderate enhancement of the caudal colliculi and vestibular nuclei lesions. No other abnormal enhancement is visible. The conformation of the brain is normal with no gyral or sulcal abnormalities. The rest of the grey and white matter are normal in signal intensity with no signal alterations. The ventricular system is normal in size and shape. There is a normal size and shape to the pituitary gland. No cranial nerve abnormalities are visible. The extra-cranial structures are normal.

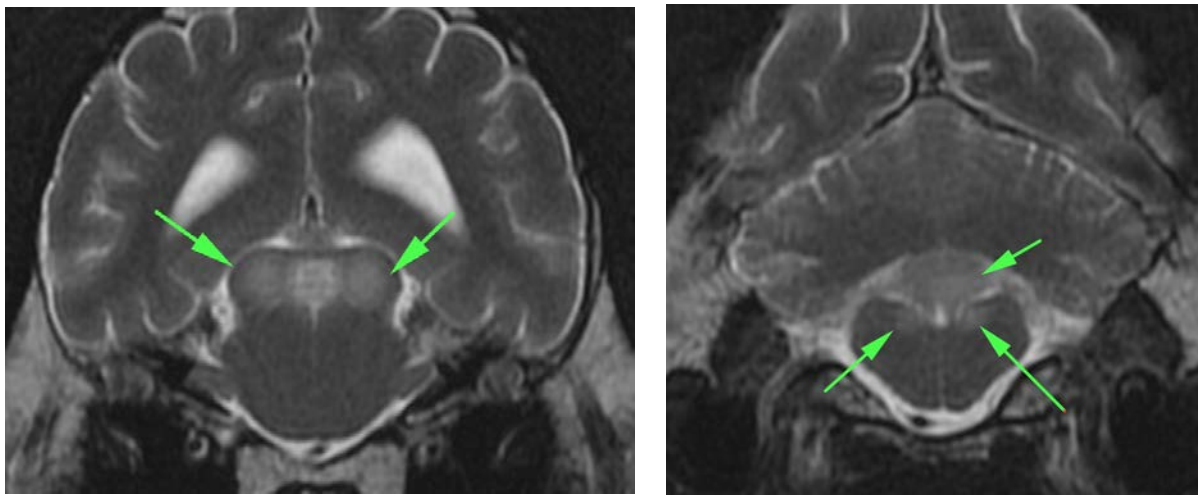

Fig: Note bilaterally symmetrical lesions in the caudal colliculi, vestibular nuclei and cerebellar nodulus



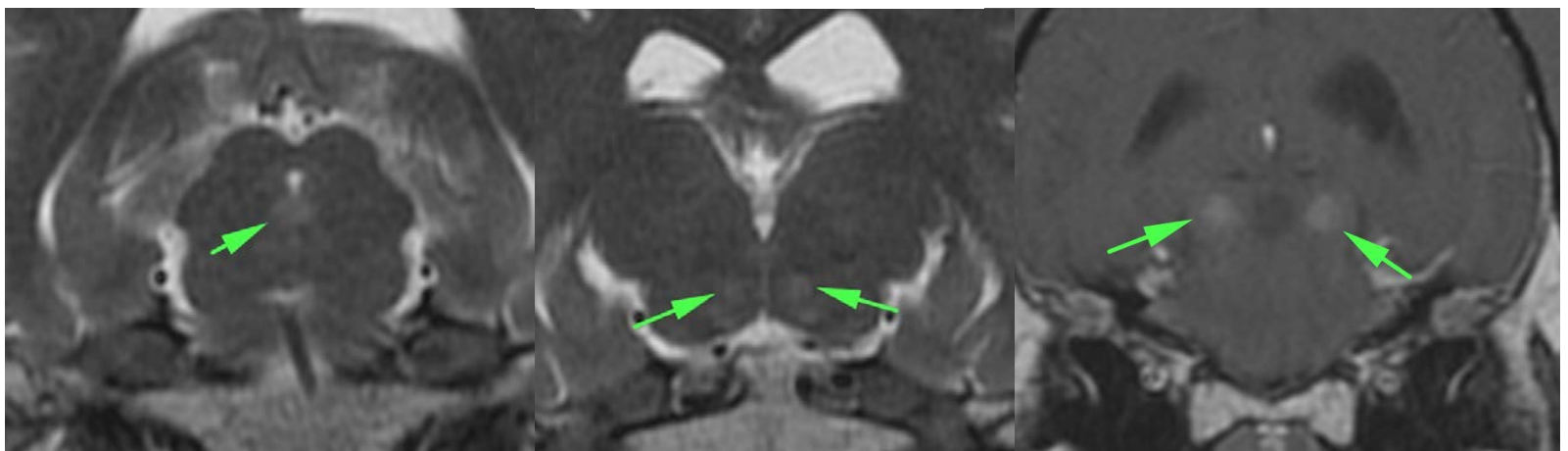

Note lesions in the para-aqueductal grey matter and thalamus
Enhancement of the caudal colliculi lesions

Conclusions:

- Thiamine deficiency

Additional comments:

The presence of bilaterally symmetrical lesions is highly suggestive of a metabolic encephalopathy or toxicoses. The distribution of the lesions in this case is highly suggestive/pathognomonic for thiamine deficiency but definitive diagnosis would require measurement of thiamine levels. Enhancement of lesions in thiamine deficiency is seen sporadically and is not unusual.

If you have any queries regarding this report then please "Add a comment" on the VetCT platform or contact info@vet-ct.com



Reported by VetCT

t. +44 (0) 1223 790439 **www.vet-ct.com** **e.** info@vet-ct.com

Co Number 6955449 Registered Office in UK VetCT, Broers Building, 21 JJ Thomson Avenue, Cambridge, CB3 0FA, United Kingdom
ABN 24601862220 Registered Office in Australia VetCT, Unit 3, 6 Riseley Street, Applecross, WA 6153, Australia

This report is based on the available history and radiographic interpretation only and not on a physical examination of the patient. It has been prepared specifically for interpretation by the currently licensed and registered veterinary surgeon responsible for the care of this patient.

Notes from the comments:

Hi all!

Thank you for your report, and an (unexpected but fixable) answer to the severe rapidly progressive neurological signs in this older boy! I have a quick question for the neurologists, if possible: Patient was started on levetiracetam and received a partial load of phenobarbitone for the seizures he suffered prior to presentation. Now that we are treating his thiamine deficiency and expect his seizures to resolve, at what point do we discontinue the AEDs? Is it ok to discontinue the phenobarbitone and continue the levetiracetam for a bit longer (e.g. 1-2 weeks) until his neurological signs have significantly improved? Or do you recommend suppressing the seizure focus for longer prior to weaning off?

Thanks,
Client

Hi,

Thank you very much for contacting VetCT again. My name is [] and I am a Diplomate in Neurology, very nice to meet you! This is a very interesting case. Based on the imaging results I would recommend full bloods (CBC and serum biochemistry with pre- and post-prandial bile acids) to rule out an hepatic encephalopathy, and thiamine levels. It would also be important to ask the owners for possible toxics, the exact diet of the patient (if they cook the food, if they put it in the microwave, which could cause thiamine problems), etc. If the diet is commercial and nothing else is relevant in the history it would be worth letting the food company know about this case, just to make sure it is not a formulation problem.

Regarding the antiepileptic medication I would keep 1 of the drugs for approx. 6 months. If the owners can afford it, or the dog has any liver abnormalities, I would keep the levetiracetam. It is the safest drug and does not have any interaction with the liver. However, it can have "honey-moon effect" and with time is less effective. If in 6 months the animal does not have any seizures, then I would gradually withdraw the medication by 25% every 2-3 weeks.

If the liver is ok and the animal has further seizures, then the phenobarbital is more likely to control the seizures. In that case I would stop the levetiracetam and keep the phenobarbital for 6 months and then gradually withdraw the medication by 25% every 3-4 weeks.

If after stopping the medication the animal suffers further seizures, then antiepileptic drugs lifelong would be recommended. Even if, as you say, this is a "treatable" condition and the most likely is that seizures will stop after this being fixed, there is a chance that the seizures have created an epileptic focus in the brain that could cause further seizures in the future, that is why we recommend to keep the antiepileptic drugs a little bit longer.

Thank you again for contacting VetCT and do not hesitate to contact us if you have any queries

Best wishes,
Neurologist at VetCT

This report/advice is based on the available history and information provided and not on a physical examination of the patient. It must therefore only be interpreted by a currently licensed and registered veterinary surgeon responsible for the care of this patient

Hi,

Thank you so much for your input on this case! After the MRI report came back, we did a little more digging about the commercial diet this dog is fed. 3 months ago, the owners swapped the dog onto this commercial "meatball" diet because the dog had tie-back surgery for laryngeal paralysis, and they were told to feed the dog "meatballs" to decrease risk of aspiration. Interestingly, we found there was a news piece from 2011 about a rottweiler that developed thiamine deficiency after eating this exact diet! It apparently was found to contain excessive levels of sulfur dioxide, which breaks down thiamine and leads to thiamine deficiency.

Anyway, I really appreciate your advice on the ongoing AED therapy as well! Hopefully we can bring him back from the brink!

Warm regards,

Client



Reported by VetCT

t. +44 (0) 1223 790439 www.vet-ct.com e. info@vet-ct.com

Co Number 6955449 Registered Office in UK VetCT, Broers Building, 21 JJ Thomson Avenue, Cambridge, CB3 0FA, United Kingdom
ABN 24601862220 Registered Office in Australia VetCT, Unit 3, 6 Riseley Street, Applecross, WA 6153, Australia

This report is based on the available history and radiographic interpretation only and not on a physical examination of the patient. It has been prepared specifically for interpretation by the currently licensed and registered veterinary surgeon responsible for the care of this patient.

Reporting Service: XR

Species: Feline Breed: Tonkinese Sex: Male Entire Age: 3 months

Clinical History:

4 month old male Tonkinese fell off bed this morning and became acutely non-weight bearing.

Questions to be answered:

RHL: confirm slipped capital physis and no other abnormalities, as possible, given stool in colon
LHL: distal to stifle, possible bony changes to tibia and fibula, best seen as a possible step of one region of cortical bone on the frog legged VD; differentials or thoughts?

Number of series / images: 3 / 4

Series: PELVIS DORSO-VENTRAL SMA, PELVIS LATERAL SMA, STIFLE LATERAL

SMA Study dated: 19/Sep/2021

Study received: 19/Sep/2021

Anatomic regions: Pelvis/tail



Reported by VetCT

t. +44 (0) 1223 790439 www.vet-ct.com e. info@vet-ct.com

Co Number 6955449 Registered Office in UK VetCT, Broers Building, 21 JJ Thomson Avenue, Cambridge, CB3 0FA, United Kingdom
ABN 24601862220 Registered Office in Australia VetCT, Unit 3, 6 Riseley Street, Applecross, WA 6153, Australia

This report is based on the available history and radiographic interpretation only and not on a physical examination of the patient. It has been prepared specifically for interpretation by the currently licensed and registered veterinary surgeon responsible for the care of this patient.

Details of study and technical comments: Orthogonal pelvic and lateral pelvic limb radiographs are available for interpretation. The study is diagnostic.

Diagnostic interpretation:

The femoral cortices are thin as compared to the tibial cortices. There are oblique folding fractures in the left distal femoral metaphysis (dark blue arrowheads) and left tibial and fibular proximal diaphyses (light pink arrowheads). Faint periosteal proliferation surrounds the fracture margins of the tibial and fibular fracture sites. The distal femoral segment is mildly cranially angulated with cranial angulation of the proximal tibial segment. There is a stair-step like lesion in the left tibial distal diaphyses (light mint circle) in the caudal cortex, as compared to the right.

The right tibial proximal metaphyseal caudal cortex is bulging caudally with smooth increased periosteal proliferation (tan arrowhead).

The left talar ridges are sclerotic and the margins are ill-defined from the distal tibial epiphysis on the lateral image, as compared to the right. The right and left calcanei are lucent within the body, with an ill-defined trabecular pattern and the cortices are thin.

The right hind soft tissues are thicker than the left cranially, however, the right limb is more flexed than the left.



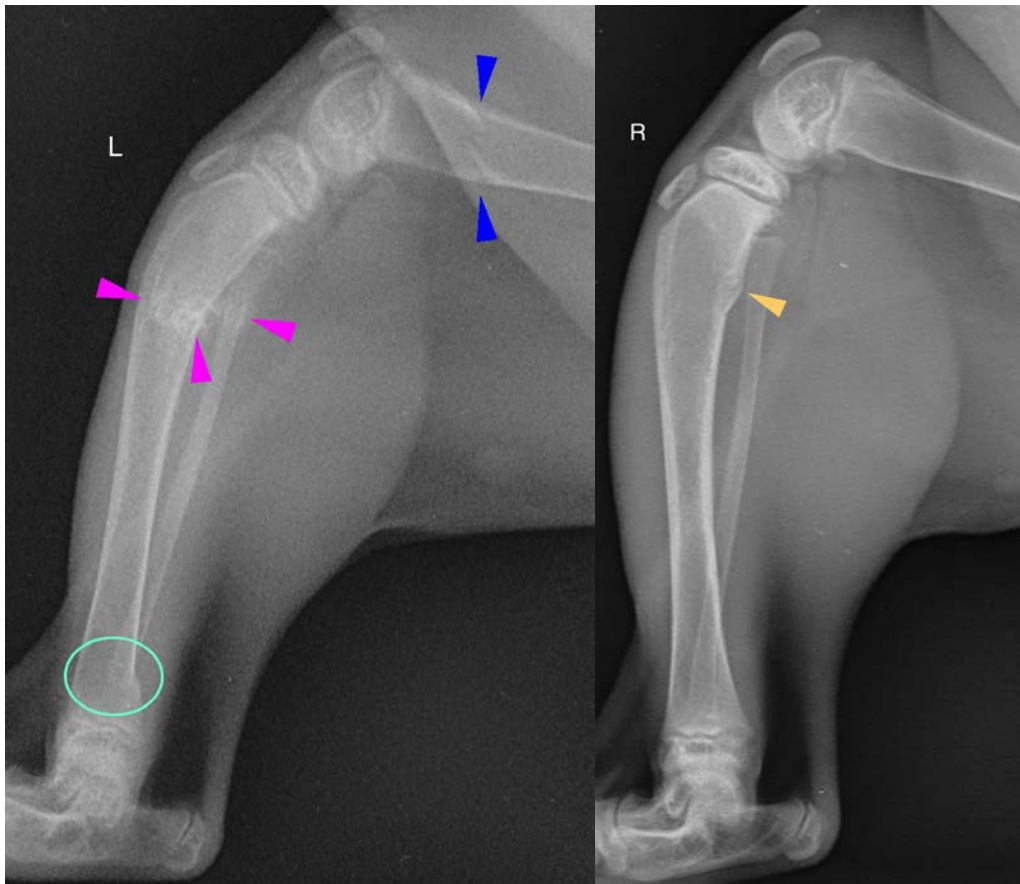

The right proximal femoral physis is wide caudally (pink arrowhead) and narrowed cranially on the VD image. There is mild increased sclerosis of the right femoral neck as compared to the left. Additionally, there is faint,



Reported by VetCT

t. +44 (0) 1223 790439 www.vet-ct.com e. info@vet-ct.com

Co Number 6955449 Registered Office in UK VetCT, Broers Building, 21 JJ Thomson Avenue, Cambridge, CB3 0FA, United Kingdom
ABN 24601862220 Registered Office in Australia VetCT, Unit 3, 6 Riseley Street, Applecross, WA 6153, Australia

This report is based on the available history and radiographic interpretation only and not on a physical examination of the patient. It has been prepared specifically for interpretation by the currently licensed and registered veterinary surgeon responsible for the care of this patient.

thin osseous formation along the cranial margin of the right femoral neck (white arrowhead). On the lateral image, the right proximal physis is indistinct. Increased soft tissue opacity surrounds the left coxofemoral joint. The pelvic canal (light blue arrowheads) is narrowed caudally, and the obturator foramen (lime green arrows) are obliquely angled, with both lacking the expected round shape. The ilial crests (black arrows) and ischial tuberosities (orange arrowheads) are osteoluculent and poorly defined on the VD dorsal image



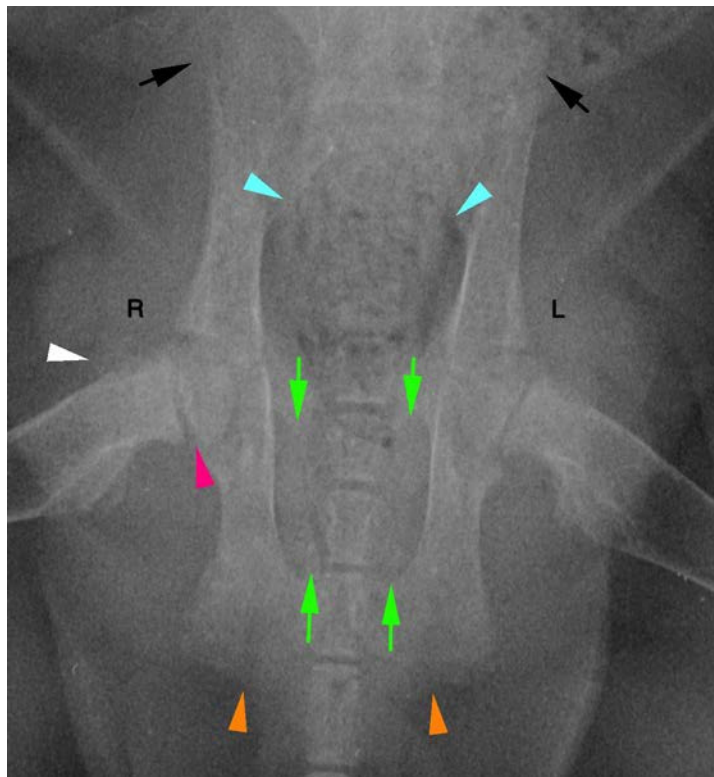

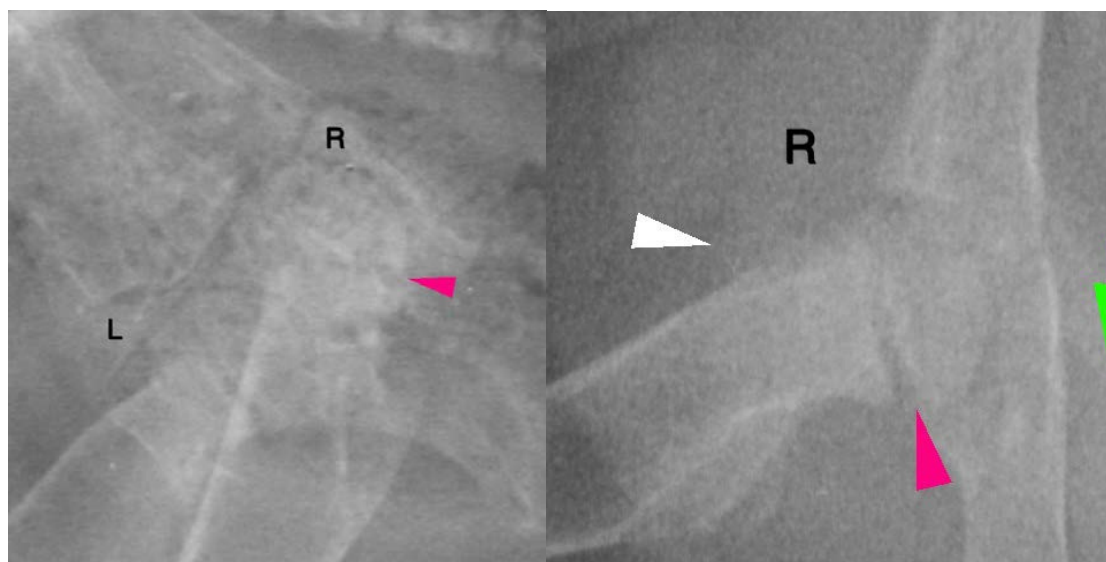

Reported by VetCT

t. +44 (0) 1223 790439 www.vet-ct.com e. info@vet-ct.com

Co Number 6955449 Registered Office in UK VetCT, Broers Building, 21 JJ Thomson Avenue, Cambridge, CB3 0FA, United Kingdom
ABN 24601862220 Registered Office in Australia VetCT, Unit 3, 6 Riseley Street, Applecross, WA 6153, Australia

This report is based on the available history and radiographic interpretation only and not on a physical examination of the patient. It has been prepared specifically for interpretation by the currently licensed and registered veterinary surgeon responsible for the care of this patient.

The vertebral lamina, pedicles, and articular processes of the caudal thoracic and lumbar vertebra are diffusely osteolucent and ill-defined. On the ventrodorsal image, the lumbar transverse processes are also ill-defined. Yellow arrowheads demark both changes.



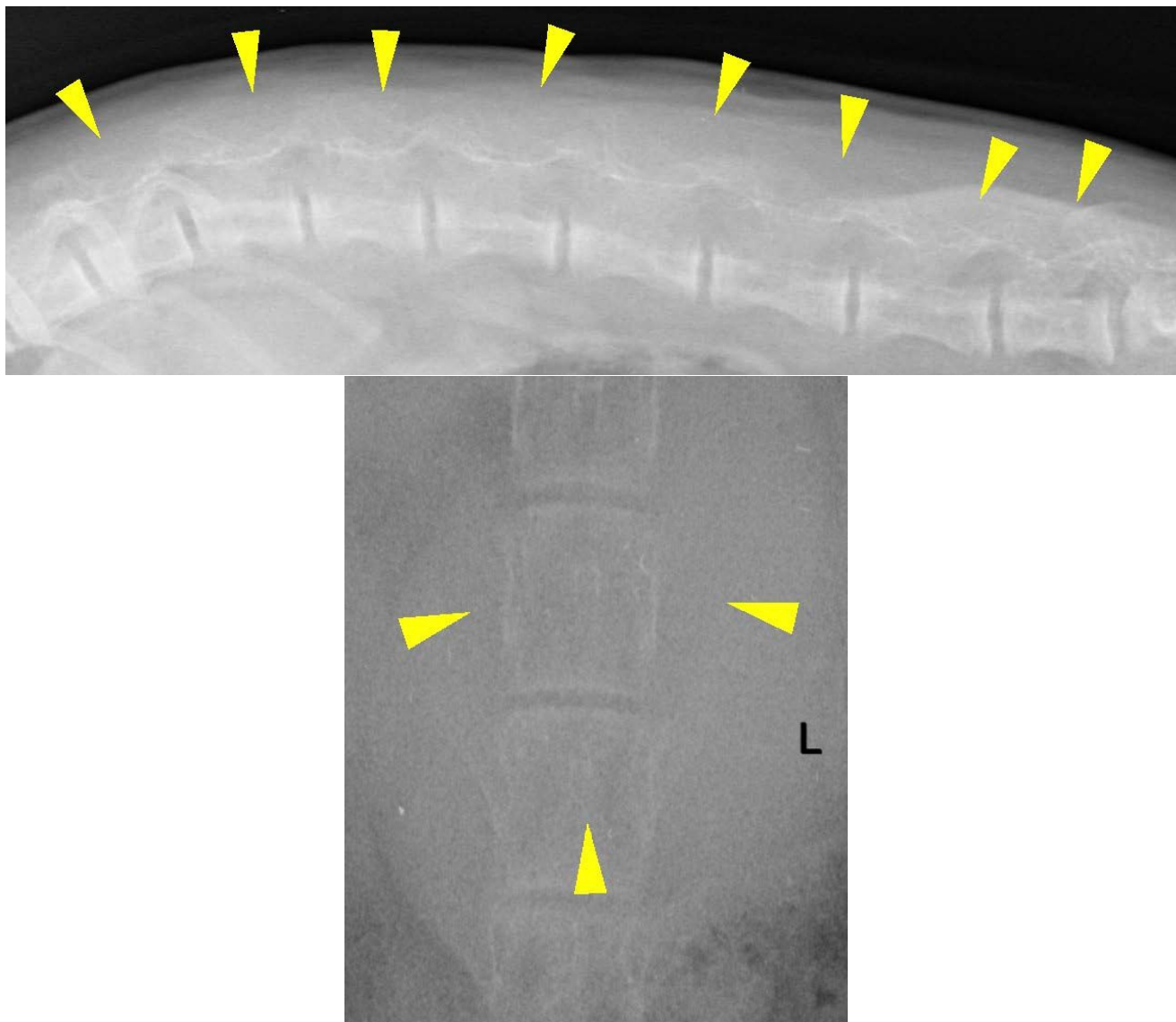

The abdominal serosal margin detail is normal with no abnormalities noted. Conclusions:

- Left femoral distal metaphyseal and left tibia/fibular proximal diaphyseal pathological folding fractures
- Wide left proximal femoral physes, likely indicates a capital physal fracture, with regional soft tissue swelling

Right tibial proximal metaphyseal periosteal proliferation

- Diffuse osteopenia of the lumbar vertebrae and pelvis, with narrowing of the pelvic canal, as described



Reported by VetCT

t. +44 (0) 1223 790439 www.vet-ct.com e. info@vet-ct.com

Co Number 6955449 Registered Office in UK VetCT, Broers Building, 21 JJ Thomson Avenue, Cambridge, CB3 0FA, United Kingdom
ABN 24601862220 Registered Office in Australia VetCT, Unit 3, 6 Riseley Street, Applecross, WA 6153, Australia

This report is based on the available history and radiographic interpretation only and not on a physical examination of the patient. It has been prepared specifically for interpretation by the currently licensed and registered veterinary surgeon responsible for the care of this patient.

Additional comments:

The above findings are most consistent with nutritional secondary hyperparathyroidism resulting in osteomalacia from calcium or phosphorus imbalance, (all meat diets). Primary hyperparathyroidism is considered less likely but not excluded. The osseous changes to the right tibia may suggest a prior healing fracture.

An extended leg ventrodorsal image is recommended for evaluation of the right proximal femoral physis to better assess a slipped capital physis. The widened physis does suggest that this is fractured.

Diet changes are recommended. Parathyroid hormone and ionized calcium levels may also be recommended.

If you have any queries regarding this report then please "Add a comment" on the VetCT platform or contact info@vet-ct.com



Reported by VetCT

t. +44 (0) 1223 790439 **w.** www.vet-ct.com **e.** info@vet-ct.com

Co Number 6955449 Registered Office in UK VetCT, Broers Building, 21 JJ Thomson Avenue, Cambridge, CB3 0FA, United Kingdom

ABN 24601862220 Registered Office in Australia VetCT, Unit 3, 6 Riseley Street, Applecross, WA 6153, Australia

This report is based on the available history and radiographic interpretation only and not on a physical examination of the patient. It has been prepared specifically for interpretation by the currently licensed and registered veterinary surgeon responsible for the care of this patient.



Teleradiology | Teleconsulting | Education

Reporting Service: CT

Species: Reptile/Amphibian Breed: Tortoise/Turtle Sex: Female Entire Age: 5 years

Clinical History:

diarrhoea and vomiting bloods: high AST, CK

Questions to be answered:

What is the cause of the vomiting/diarrhoea?

Any signs of liver problems?

Number of series / images: 3 / 4400

Series: 2.0, BODY 0.5, BONE 0.5

Study dated: 07/04/2021

Study received: 07/04/2021

Anatomic regions: Thorax, Head, Abdomen

Details of study and technical comments: A full-body CT study of a turtle is available for interpretation. The study consists of pre-and postcontrast series processed with high and low-frequency reconstruction algorithms. The study is of excellent diagnostic quality.



Reported by VetCT

t. +44 (0) 1223 790439 www.vet-ct.com e. info@vet-ct.com

Co Number 6955449 Registered Office in UK VetCT, Broers Building, 21 JJ Thomson Avenue, Cambridge, CB3 0FA, United Kingdom
ABN 24601862220 Registered Office in Australia VetCT, Unit 3, 6 Riseley Street, Applecross, WA 6153, Australia

This report is based on the available history and radiographic interpretation only and not on a physical examination of the patient. It has been prepared specifically for interpretation by the currently licensed and registered veterinary surgeon responsible for the care of this patient.

Diagnostic interpretation: HEAD

The nasal cavities are symmetrically gas-filled. The nasopharynx is unremarkable. The position of the globes is symmetric, and the globes are normal in size and shape. The middle ear cavities are gas-filled. There are no intracranial abnormalities noted.

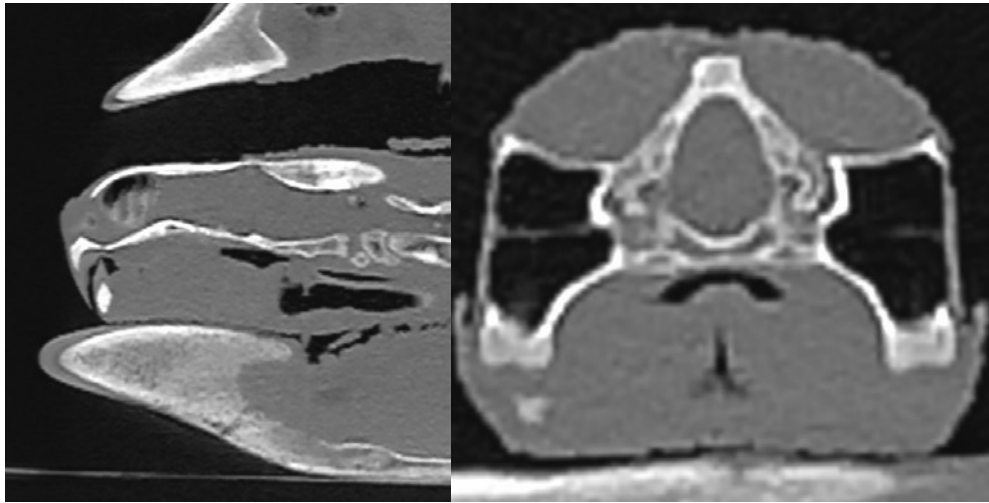

Figure 1. Sagittal and transverse images of the head documenting its normal appearance.

COELOM

The trachea and main stem bronchi are uniformly gas-filled. The lungs occupy maximally $\frac{1}{2}$ of the height of the coelom and are unremarkable.



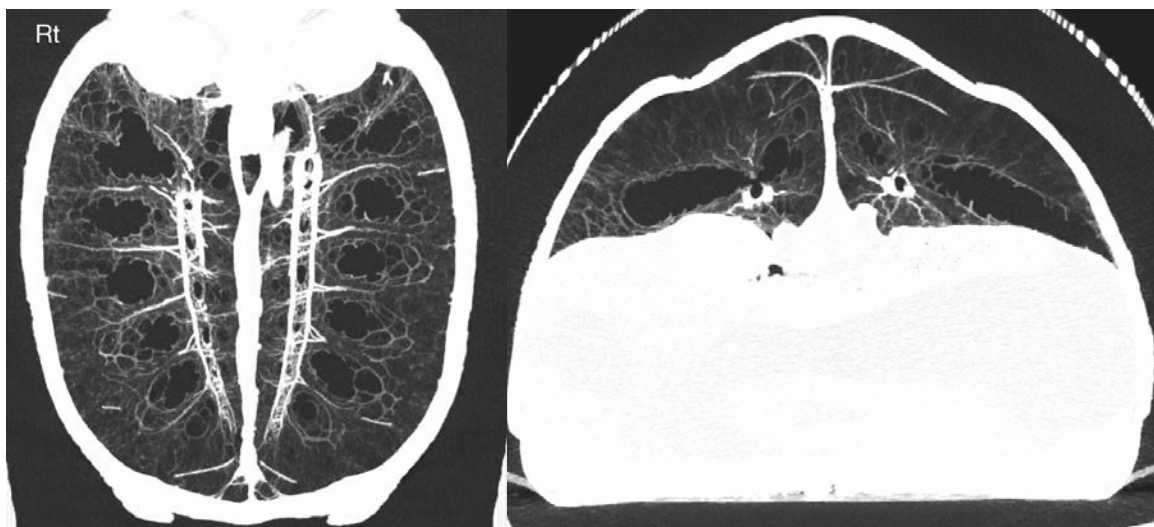

Figure 2. Dorsal and transverse thick-slab, maximum intensity projection images of the coelom demonstrating normal architecture and vascularisation of the lungs.

The thyroid gland cannot be well delineated the cardiovascular structures are unremarkable. The liver is normal in size and shape; it is diffusely hypoattenuating in the precontrast study (HU=7) and shows a heterogeneous contrast enhancement. The walls of the gallbladder are thick and show a strong contrast enhancement; a minimal amount of bile is noted within its lumen.



Reported by VetCT

t. +44 (0) 1223 790439 **www.vet-ct.com** **e.** info@vet-ct.com

Co Number 6955449 Registered Office in UK VetCT, Broers Building, 21 JJ Thomson Avenue, Cambridge, CB3 0FA, United Kingdom

ABN 24601862220 Registered Office in Australia VetCT, Unit 3, 6 Riseley Street, Applecross, WA 6153, Australia

This report is based on the available history and radiographic interpretation only and not on a physical examination of the patient. It has been prepared specifically for interpretation by the currently licensed and registered veterinary surgeon responsible for the care of this patient.



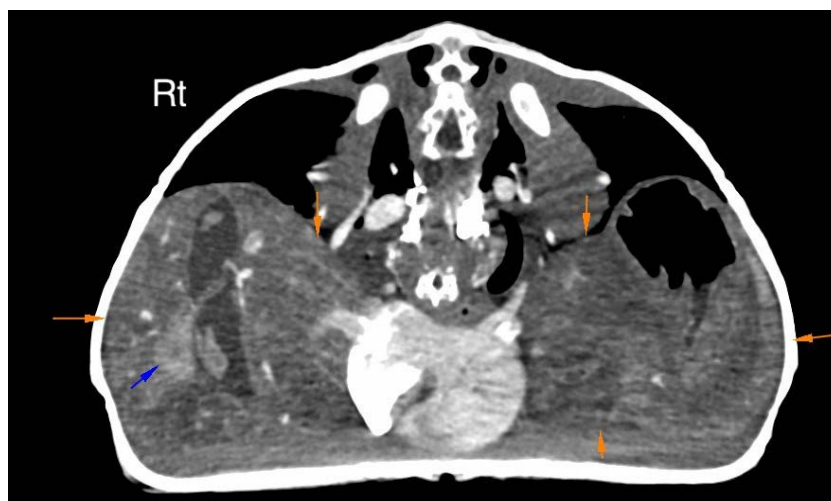

Figure 3. Transverse postcontrast image of the coelom. The orange arrows indicate the liver, which is heterogeneous. The blue arrow points at the gallbladder; please note its thick walls.

The spleen is homogeneous soft-tissue attenuating; it measures approximately (CrCd x ML x DV = 3.4 cm x 3.8 cm x 2.7 cm).

Caudally to the liver, there is a large accumulation of fluid attenuating material. It seems to be well defined and causes a dorsal displacement of the intestines. However, in its most cranial aspect, in the midline, a very thin, soft tissue attenuating structure crosses it. Moreover, there is a small amount of fluid between the coelomic wall and the liver, between the segments of the right division of the liver and between the stomach and left part of the liver.

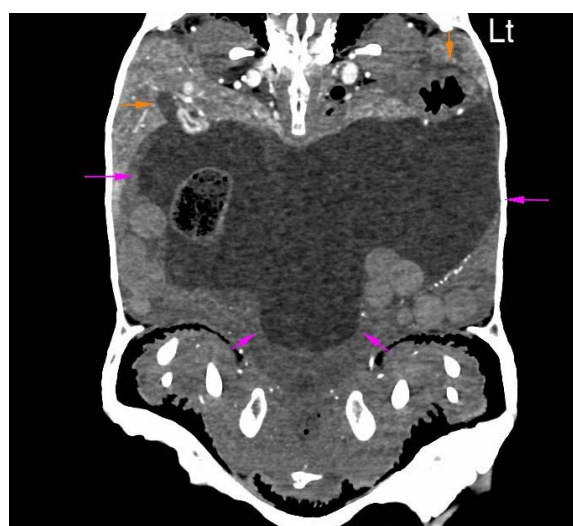

Figure 4. Dorsal postcontrast image of the coelom. The pink arrows indicate coelomic fluid, which seems to be well defined. The orange arrows indicate fluid between the segments of the liver and the liver and stomach.

Multiple, differently sized (up to 2.4 cm), homogeneous, soft tissue attenuating follicles are noted in the left and right caudal aspect of the coelom; few have a hypoattenuating peripheral rim. The kidneys are bilaterally symmetric, normal in size and shape, and they show mildly heterogeneous contrast enhancement.



Reported by VetCT

t. +44 (0) 1223 790439 **www.vet-ct.com** **e.** info@vet-ct.com

Co Number 6955449 Registered Office in UK VetCT, Broers Building, 21 JJ Thomson Avenue, Cambridge, CB3 0FA, United Kingdom
ABN 24601862220 Registered Office in Australia VetCT, Unit 3, 6 Riseley Street, Applecross, WA 6153, Australia

This report is based on the available history and radiographic interpretation only and not on a physical examination of the patient. It has been prepared specifically for interpretation by the currently licensed and registered veterinary surgeon responsible for the care of this patient.

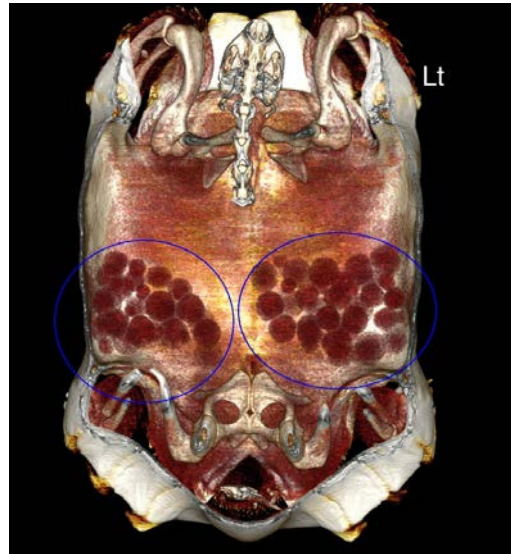

Figure 5. Dorsal volume-rendered image of the coelom with removed dorsal part of the carapace. The blue circles indicate ovarian follicles.

The stomach contains a small amount of gas and mixed gas and soft tissue attenuating material. The duodenum contains a small amount of fluid; its wall is focally thickened. The small intestines are mostly empty. The colon contains a moderate amount of formed faecal material.

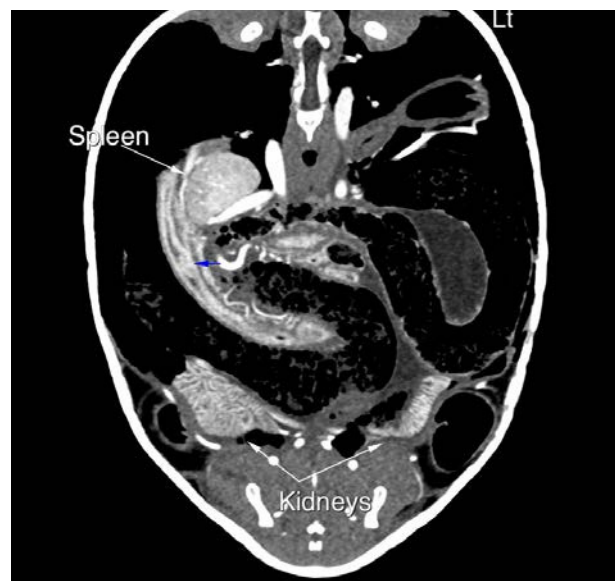

Figure 6. Dorsal image of the coelom. The blue arrow points at the focally thickened wall of the duodenum.

Conclusions:

1. Moderate generalised hepatopathy.
 - a. Cholecystitis is possible.
2. Multiple ovarian follicles. Follicular stasis cannot be ruled out.
3. Suspicion of a focal mural lesion of the duodenum.

Large amount of fluid in the coelom. It represents most likely a combination of the distended urinary bladder and mild coelomic effusion. Severe coelomic effusion cannot be ruled out but is considered much less likely.

4. Hypothyroidism is possible.



Reported by VetCT

t. +44 (0) 1223 790439 **www.vet-ct.com** **e.** info@vet-ct.com

Co Number 6955449 Registered Office in UK VetCT, Broers Building, 21 JJ Thomson Avenue, Cambridge, CB3 0FA, United Kingdom

ABN 24601862220 Registered Office in Australia VetCT, Unit 3, 6 Riseley Street, Applecross, WA 6153, Australia

This report is based on the available history and radiographic interpretation only and not on a physical examination of the patient. It has been prepared specifically for interpretation by the currently licensed and registered veterinary surgeon responsible for the care of this patient.

Additional comments:

The diffuse decreased attenuation of the liver may be physiologic due to vitellogenesis or due to hepatic lipidosis. The heterogeneous contrast enhancement may be due to the very early phase of the post-contrast study. Hepatitis or much less likely diffuse hepatic neoplasia cannot be ruled out. The clinical significance of the focal mural thickening of the duodenum is unclear; it might be artefactual due to the folding of the mucosa. A true mural lesion (inflammatory, hyperplastic, or less likely neoplastic) is possible.

If it is clinically indicated, an ultrasound of the coelom could be considered to assess further the coelomic effusion and to distinguish it from the distended urinary bladder. Serial monitoring of the ovarian follicles can help to distinguish between the physiologic follicular atresia/resorption and follicular stasis.

If you have any queries regarding this report then please "Add a comment" on the VetCT platform or contact info@vet-ct.com



Reported by VetCT

t. +44 (0) 1223 790439 www.vet-ct.com **e.** info@vet-ct.com

Co Number 6955449 Registered Office in UK VetCT, Broers Building, 21 JJ Thomson Avenue, Cambridge, CB3 0FA, United Kingdom
ABN 24601862220 Registered Office in Australia VetCT, Unit 3, 6 Riseley Street, Applecross, WA 6153, Australia

This report is based on the available history and radiographic interpretation only and not on a physical examination of the patient. It has been prepared specifically for interpretation by the currently licensed and registered veterinary surgeon responsible for the care of this patient.



Teleradiology | Teleconsulting | Education

Reporting Service: MRI

Species: Equine

Breed: Crossbreed

Sex: Mare

Age: 14 years, 9 months

Clinical History:

3/5 lame LF for 4 weeks. Blocks to PD. Doesn't switch. NAD on rads.

Questions to be answered:

Number of series / images: 31 / 490

Series: L_FORE_FOOT / PILOT, L_FORE_FOOT / PILOT OF A PILOT, L_FORE_FOOT / STIR FSE PTR, L_FORE_FOOT / STIR FSE SAG/+, L_FORE_FOOT / STIR TEST, L_FORE_FOOT / T1W 3D DTRA, L_FORE_FOOT / T1W 3D FRO, L_FORE_FOOT / T1W 3D PTR, L_FORE_FOOT / T1W 3D SAG, L_FORE_FOOT / T1W 3D TRA, L_FORE_FOOT / T2*W 3D FRO, L_FORE_FOOT / T2*W 3D SAG, L_FORE_FOOT / T2W FSE DTRA, L_FORE_FOOT / T2W FSE FTRA, L_FORE_FOOT / T2W FSE PTR

Study dated: 05/Oct/2021

Study received: 05/Oct/2021

Anatomic regions: Front foot/ pastern - Left, Front foot/ pastern - Right



Reported by VetCT

t. +44 (0) 1223 790439 www.vet-ct.com e. info@vet-ct.com

Co Number 6955449 Registered Office in UK VetCT, Broers Building, 21 JJ Thomson Avenue, Cambridge, CB3 0FA, United Kingdom
ABN 24601862220 Registered Office in Australia VetCT, Unit 3, 6 Riseley Street, Applecross, WA 6153, Australia

This report is based on the available history and radiographic interpretation only and not on a physical examination of the patient. It has been prepared specifically for interpretation by the currently licensed and registered veterinary surgeon responsible for the care of this patient.

Details of study and technical comments: MRI examination of the front feet. Images are of good diagnostic quality.

Diagnostic interpretation:

Left foot:

There is moderate effusion of the navicular bursa causing dorsal and slightly distal displacement of the collateral sesamoidean ligaments. The collateral sesamoidean ligaments are subjectively thick but symmetrical in size and with normal signal intensity.

A lesion is seen in the abaxial aspect of the lateral lobe of the deep digital flexor tendon in the presesamoidean region. The lesion has the characteristics of a dorsal core lesion and has increased signal intensity in all sequences. There is disruption of the dorsal border of the lobe at the level of the lesion.

The lesion is not seen palmar to the navicular bone although subtle increased STIR signal intensity is seen in the palmar compact bone of the navicular bone laterally. In the medial lobe, a parasagittal split is present at the same level but visible in T1W sequences only. It continues palmar to the navicular bone. At the tendon insertion a small core lesion is seen in the medial lobe in T1W sequences; the lesion is faintly visible in T2W FSE but not in STIR sequences. There is mild increased STIR signal intensity in the medial portion of the flexor surface of the distal phalanx.

The medial collateral ligament of the distal interphalangeal joint is mildly heterogeneous in T2W FSE sequences in the axial aspect of the body. The ligament is mildly enlarged but this maybe related to foot positioning during image acquisition.



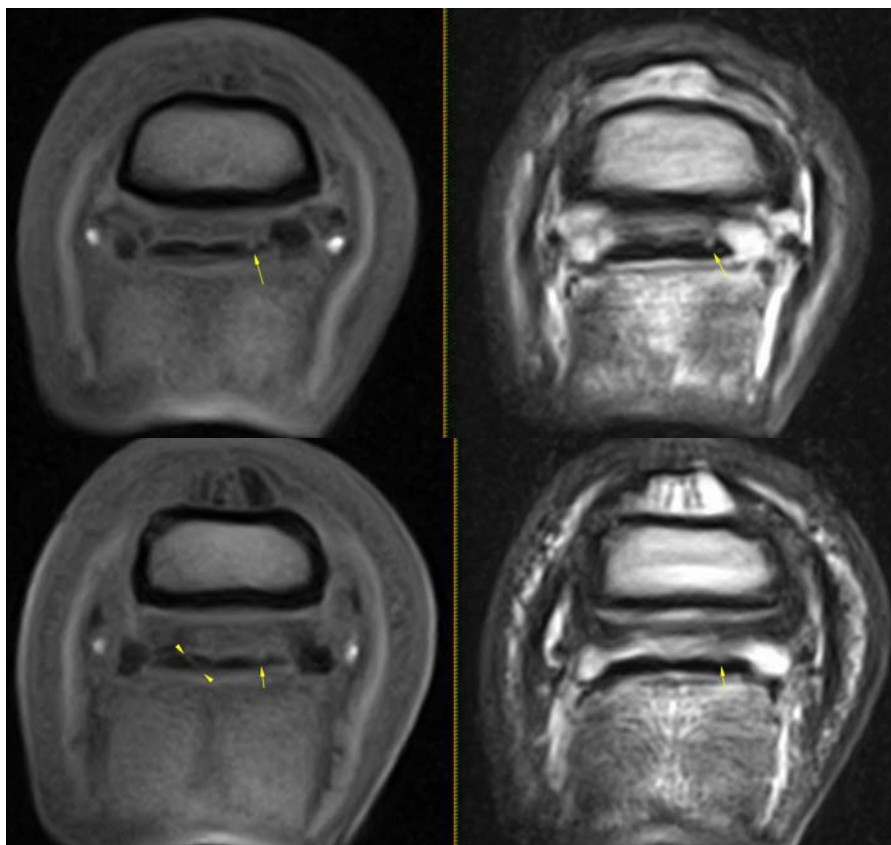

Transverse T1W GRE and T2W FSE sequences showing the active lesion in the lateral lobe (arrows) and the chronic lesion in the medial lobe (arrowheads) of the deep digital flexor tendon.



Reported by VetCT

t. +44 (0) 1223 790439 www.vet-ct.com e. info@vet-ct.com

Co Number 6955449 Registered Office in UK VetCT, Broers Building, 21 JJ Thomson Avenue, Cambridge, CB3 0FA, United Kingdom

ABN 24601862220 Registered Office in Australia VetCT, Unit 3, 6 Riseley Street, Applecross, WA 6153, Australia

This report is based on the available history and radiographic interpretation only and not on a physical examination of the patient. It has been prepared specifically for interpretation by the currently licensed and registered veterinary surgeon responsible for the care of this patient.

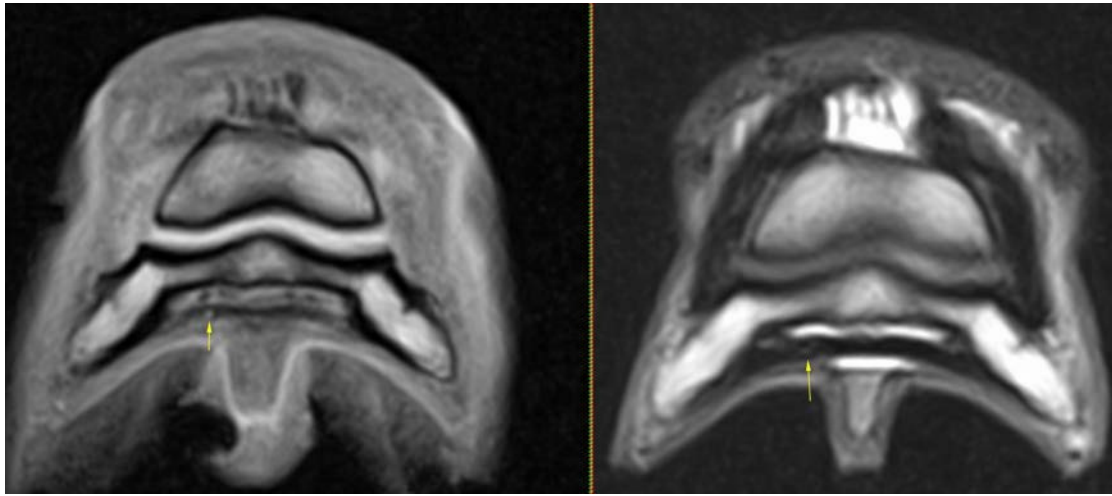

Transverse T1W GRE and T2W FSE sequences showing the focal insertional lesion in the medial lobe of the deep digital flexor tendon – subacute/chronic in nature.

Right foot:

A large T1W and T2W hyperintense lesion extends deeply into the spongiosa of the navicular bone from the level of the distal third of the sagittal ridge. Hyperintensity in T2W FSE and STIR sequences is seen within the palmar cortex at this level. The lesion is surrounded by a much larger area of reduced T1 and T2*W signal intensity and increased STIR signal intensity which involves almost the entire dorsopalmar depth of the bone axially.

A T1 hyperintense parasagittal split is seen palmar to the navicular bone. The navicular bursa is moderately effused. No active lesions of the deep digital flexor tendon are identified in this limb. The medial collateral ligament of the distal interphalangeal joint has similar appearance to that of the left limb.



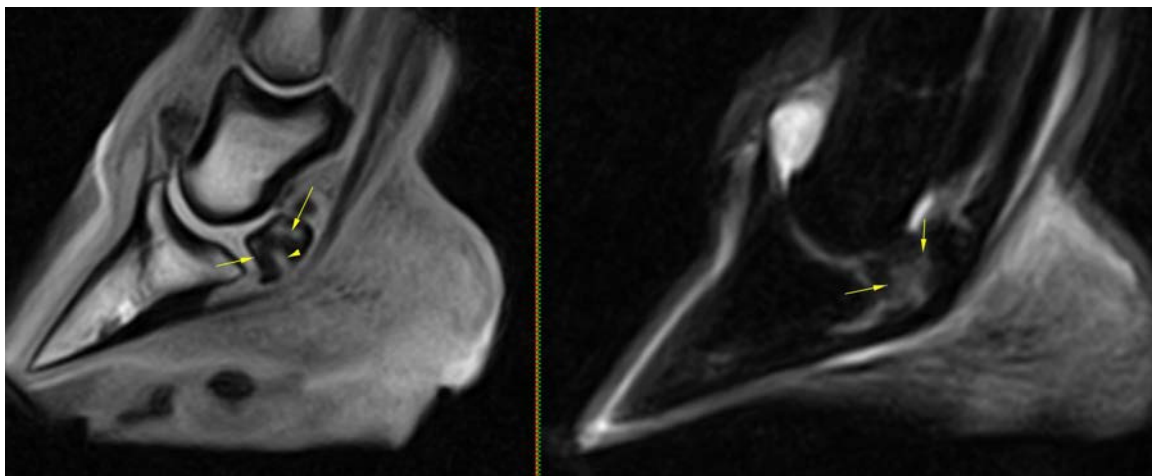

Sagittal T1W GRE and STIR sequences showing the hyperintensity associated with the flexor cortex of the navicular bone (arrowhead) and the surrounding signal alteration (arrows).



Reported by VetCT

t. +44 (0) 1223 790439 www.vet-ct.com e. info@vet-ct.com

Co Number 6955449 Registered Office in UK VetCT, Broers Building, 21 JJ Thomson Avenue, Cambridge, CB3 0FA, United Kingdom
ABN 24601862220 Registered Office in Australia VetCT, Unit 3, 6 Riseley Street, Applecross, WA 6153, Australia

This report is based on the available history and radiographic interpretation only and not on a physical examination of the patient. It has been prepared specifically for interpretation by the currently licensed and registered veterinary surgeon responsible for the care of this patient.

Conclusions:

Active lateral lobe deep digital flexor tendinopathy in the left limb in the presesamoidean area.

Secondary navicular bursa effusion.

Subacute/chronic tendinopathy affecting the medial lobe in the left limb.

- Large erosion of the palmar compact bone of the navicular bone in the RIGHT limb with evidence of surrounding bone oedema.

Bilateral mild desmopathy of the medial collateral ligament of the distal interphalangeal joint.

Additional comments:

- The lesion in the lateral lobe of the deep digital flexor tendon is the most likely cause for the current

lameness observed.

- Despite no lameness is currently seen in the right limb the navicular bone pathology observed is unlikely to be incidental.

If you have any queries regarding this report then please "Add a comment" on the VetCT platform or contact info@vet-ct.com



Reported by VetCT

t. +44 (0) 1223 790439 **www.vet-ct.com** **e.** info@vet-ct.com

Co Number 6955449 Registered Office in UK VetCT, Broers Building, 21 JJ Thomson Avenue, Cambridge, CB3 0FA, United Kingdom

ABN 24601862220 Registered Office in Australia VetCT, Unit 3, 6 Riseley Street, Applecross, WA 6153, Australia

This report is based on the available history and radiographic interpretation only and not on a physical examination of the patient. It has been prepared specifically for interpretation by the currently licensed and registered veterinary surgeon responsible for the care of this patient.

DISCOVER

the VetCT difference

Connect with us today!



CONTACT US

info@vet-ct.com
vet-ct.com



VETCT

Teleradiology | Teleconsulting | Education